





Guttate Psoriasis

Pearls

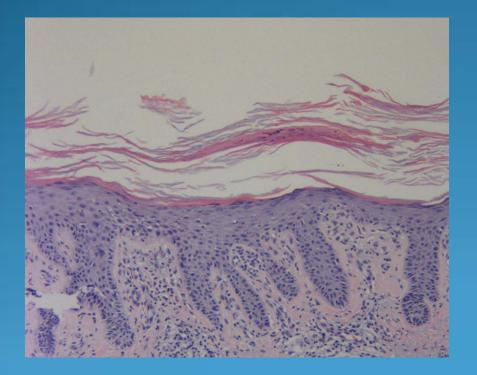

- Fine parakeratotic scale with neutrophils in horn
- Not well developed epidermal psoriasiform changes
- May have focal granular layer

Extravasated rbcs in papillary dermis associated with capillary tortuosity